

The protective effect of astaxanthin on cisplatin-induced ototoxicity

Suat Terzi^{1,A,B,D}, Abdulkadir Özgür^{2,B,C}, Metin Çeliker^{1,B,C}, Tolga Mercantepe^{3,C,D},
Adnan Yılmaz^{4,B,C}, Levent Tümkiye^{3,B,C}, Şeyma Kaya^{1,C}, Emine Demir^{1,E,F}, Engin Dursun^{1,E,F}

¹ Department of Otorhinolaryngology, Faculty of Medicine, Recep Tayyip Erdogan University, Rize, Turkey

² Department of Otorhinolaryngology, Samsun Health Practices and Research Center, Ondokuz Mayıs University, Turkey

³ Department of Histology and Embryology, Faculty of Medicine, Recep Tayyip Erdogan University, Rize, Turkey

⁴ Department of Biochemistry, Faculty of Medicine, Recep Tayyip Erdogan University, Rize, Turkey

A – research concept and design; B – collection and/or assembly of data; C – data analysis and interpretation;

D – writing the article; E – critical revision of the article; F – final approval of the article

Advances in Clinical and Experimental Medicine, ISSN 1899–5276 (print), ISSN 2451–2680 (online)

Adv Clin Exp Med. 2021;30(3):315–321

Address for correspondence

Suat Terzi

E-mail: drsterzi@hotmail.com

Funding sources

This work was supported by Recep Tayyip Erdogan University Scientific Research Project Unit (RTEUBAP) under the project number of 2016/360. Compliance with ethical standards; the study was performed in accordance with the 2011 Guide for the Care and Use of Laboratory Animals

Conflict of interest

None declared

Received on August 23, 2020

Reviewed on September 18, 2020

Accepted on February 4, 2021

Published online on March 31, 2021

Abstract

Background. Promising studies have been conducted with many substances to reduce the ototoxic effects of cisplatin, but there is no treatment that completely eliminates the ototoxic effect.

Objectives. To determine the effectiveness of astaxanthin (ASX) as a protective agent against cisplatin-induced ototoxicity.

Materials and methods. Thirty-six rats were randomly divided into 6 groups. Group 1 received no drug injections except for anesthetics; group 2 received intraperitoneal (IP) olive oil only for 8 days; group 3 received only IP ASX 75 mg/kg dissolved in olive oil for 8 days; group 4 received a single dose of only IP 16 mg/kg cisplatin on the 5th day; group 5 received 25 mg/kg ASX IP daily for 8 days and a single 16 mg/kg dose of cisplatin on the 5th day; group 6 received 75 mg/kg ASX IP daily for 8 days and a single 16 mg/kg dose of cisplatin on the 5th day. The animals were tested for distortion product otoacoustic emissions (DPOAE) before and 3 days after cisplatin treatment. The animals in all groups were sacrificed under anesthesia on the 10th day. Before sacrifice, inferior vena cava blood samples were drawn into commercial tubes for biochemical analysis and their cochlea were prepared for histological analysis.

Results. The ASX+cisplatin groups demonstrated significantly higher DPOAE thresholds when compared to the cisplatin-only group ($p < 0.05$). The ASX 25 mg/kg/day+cisplatin group showed a significant increase in total antioxidant capacity compared to the cisplatin-only group, whereas the ASX 75 mg/kg/day+cisplatin group had significantly lower total oxidative stress and oxidative stress index. Histologic results showed that the cortical organ was better preserved in the ASX+cisplatin groups compared to the cisplatin-only group, and the degeneration in the spiral ganglion and inner and outer hair cells was less visible in the ASX groups.

Conclusions. Astaxanthin can protect hearing from cisplatin-induced ototoxicity, prevent cellular degeneration and significantly reduce oxidative stress.

Key words: cisplatin, astaxanthin, ototoxicity

Cite as

Terzi S, Özgür A, Çeliker M, et al. The protective effect of astaxanthin on cisplatin-induced ototoxicity.

Adv Clin Exp Med. 2021;30(3):315–321.

doi:10.17219/acem/133081

DOI

10.17219/acem/133081

Copyright

© 2021 by Wrocław Medical University

This is an article distributed under the terms of the Creative Commons Attribution 3.0 Unported (CC BY 3.0) (<https://creativecommons.org/licenses/by/3.0/>)

Background

Cisplatin is an antineoplastic drug commonly used to treat various neoplasms, especially those in the head and neck. However, it has several side effects, including nephrotoxicity, marrow suppression, gastrointestinal disorders, and ototoxicity, which is observed in up to 36% of patients due to cisplatin use. Ototoxicity may occur within hours to days after treatment.^{1–4} Hearing loss appears to be dose-related, cumulative, bilateral and usually permanent, and occurs at a higher frequency initially. Cisplatin has been assumed to have a destructive effect, particularly by increasing free oxygen radicals on the outer hair cells in the cochlea.^{5,6} Its main cytotoxic effect is believed to be caused by its monohydrate complex reacting with nuclear DNA. Due to the close relationship between cytotoxicity and free oxygen radicals, antioxidants have been used for the prevention of ototoxicity.^{7,8}

Astaxanthin (ASX) is a natural red carotenoid pigment mainly found in certain marine organisms such as microalgae, fish and shrimps.⁹ It is a powerful extinguisher of reactive nitrogen and oxygen species (ROS), particularly monovalent oxygen.¹⁰ Humans cannot produce carotenoids and must obtain them through diet. Many studies have demonstrated the strong antioxidant,^{11–13} anti-apoptotic,^{14,15} anti-inflammatory,¹⁶ and anticancer¹⁷ activities of ASX. Moreover, ASX offers a high degree of safety.¹⁸

Objectives

Although studies have explored many substances to reduce ototoxic effects of cisplatin with promising results,^{1–4} there is no treatment that completely eliminates them. The purpose of this study was to investigate the potential protective effect of ASX against cisplatin ototoxicity.

Materials and methods

This study was approved by the Experimental Animals Ethics Committee of Recep Tayyip Erdogan University, Rize, Turkey (decision No. 2014/65). The rats used for the study were obtained from the Basic Medical Sciences Experimental Animals Application Unit of our university, and the entire study was conducted in our laboratory. The study was performed in accordance with the 2011 Guide for the Care and Use of Laboratory Animals.

Study protocol

For the purposes of this study, 36 male Wistar albino rats aged 3–3.5 months and weighing approx. 250–280 g were used. Their hearing was verified using a distortion product otoacoustic emissions (DPOAE) test. They were then randomly divided into 6 groups with 6 animals in each

group. The groups and administered treatments are shown in Table 1.

All invasive procedures were performed under anesthesia. To induce anesthesia, 50 mg/kg ketamine hydrochloride

Table 1. Groups and implemented treatments

Group	Treatment
Control (n = 6)	received no drug injections except for anesthetics
Olive oil (n = 6)	intraperitoneal (IP) olive oil only for 8 days
ASX 75 mg (n = 6)	received only IP ASX 75 mg/kg dissolved in olive oil
Cisplatin (n = 6)	received a single dose of only 16 mg/kg cisplatin IP on the 5 th day
Cisplatin+ASX 25 mg (n = 6)	received 25 mg/kg ASX IP daily for 8 days and a single 16 mg/kg dose of cisplatin IP on the 5 th day
Cisplatin+ASX 75 mg (n = 6)	received 75 mg/kg ASX IP daily for 8 days and a single 16 mg/kg dose of cisplatin IP on the 5 th day

ASX – astaxanthin.

(Ketalar; Eczacıbaşı, Istanbul, Turkey) and 10 mg/kg xylazine hydrochloride (Alfazyne; Alfasan International B.V., Woerden, the Netherlands) were administered intraperitoneally (ip.). The rats were kept in 12-hour light/dark cycles at a temperature of 22 ± 3°C and 55–60% humidity.

The doses and administration routes of ASX and cisplatin were selected based on previously published data.^{1–4,11,12} On the 10th day, inferior vena cava blood samples were collected from the rats under anesthesia for biochemical analysis, and all the animals were sacrificed. Their cochleae were removed and dissected for histopathological and biochemical analyses.

Preparation of chemicals

Cisplatin (Cisplatinum Ebewe, 1 mg/mL) was obtained from Liba laboratories (Istanbul, Turkey), and 98% pure ASX (Chemical Abstracts Service No. 472-61-7) was purchased from Sigma-Aldrich (St. Louis, USA). Astaxanthin was dissolved in olive oil to produce a concentration of 50 mg/mL prior to administration.

DPOAE testing

The DPOAE test was performed using an Otodynamics Echoport USB cochlear emissions analyzer and Otodynamics ILO software v. 6.0 (Otodynamics, London, UK) in a quiet room. An infant hearing screening probe was attached to the external auditory canal. The stimulus consisted of 2 pure tones (f_1 and f_2 ; f_1/f_2 ratio = 1.22) at a sound pressure level (SPL) of 70 dB. The results were expressed as the geometric mean of the 2 primary tones. The DPOAEs were measured at the 2 f_1 – f_2 frequency, with the microphone on the outer ear canal. The resulting otoacoustic emissions were evaluated at 2 kHz, 3 kHz, 4 kHz, 6 kHz, and 8 kHz. The DPOAE test was considered positive for signal-to-noise ratios (SNR) of 6 dB SPL. The rats in all groups were

subjected to DPOAE before the start of the experiment, and the baseline SNR values at each frequency were calculated. The DPOAE test was repeated on the 8th day of the study, and the SNR values were calculated again for comparison.

Biochemical analysis

After centrifuging the collected inferior vena cava blood samples at 3500 rpm for 5 min, the total antioxidant status (TAS) and total oxidative stress (TOS) levels were measured using an autoanalyzer (Abbott C16000; Abbott Diagnostics, Abbott Park, USA) using TAS and TOS assay kits (Rel Assay Diagnostics, Gaziantep, Turkey) in the biochemistry laboratory of our institution. The measurements were expressed as micromole (μmol) Trolox equivalent per litre.^{19,20} The oxidative stress index (OSI) was calculated using the following formula:

$$\text{OSI} = \frac{\text{TOS } (\mu\text{mol H}_2\text{O}_2 \text{ equivalent/L})}{\text{TAS } (\mu\text{mol Trolox equivalent/L})}$$

Histopathological examination

The rats' temporal bones were dissected, and their auditory bullae were opened. The lateral wall of the cochlea was removed, 2.5% glutaraldehyde solution was slowly injected and fixation was performed. The temporal bones were kept in the same solution at 4°C overnight. After fixation, the temporal bones were kept in 10% EDTA solution for decalcification at 4°C for 10 days. The cochlea specimens were dehydrated with ethanol, embedded in paraffin blocks, prepared in 5- μm sections, and stained with hematoxylin and eosin (H&E). At least 15 sections were evaluated for each rat cochlea. Histological examination was performed under a light microscope. Five microscopic areas were randomly selected from each section. Images were obtained from the basal turn of the cochlea. Signs of degeneration, such as dilation, cell apoptosis, cell degeneration, nerve degeneration, and cytoplasmic vacuolization, were scored separately by a histopathologist blinded to the groups, on a scale of 0–4, where 0 meant normal, 1 mild, 2 moderate, 3 moderate-advanced, and 4 severe.

Statistical analysis

The data were processed using SPSS v. 15.0 for Windows (SPSS Inc., Chicago, USA). The biochemical data were calculated as the mean \pm standard deviation (SD) based on the minimum and maximum values. Intergroup comparisons were made using one-way analysis of variance (ANOVA) and the Bonferroni post hoc test. The histopathological data were calculated as the median and 25–75% interquartile range (IQR) values. The Kruskal–Wallis and Tamhane T2 test was used in the comparison of histopathological data. Differences were considered significant at a value of $p < 0.05$ in all analyses.

Results

DPOAE results

The obtained SNR values were compared within and between groups. There was no significant difference in DPOAE values between the groups before the start of the experiment ($p > 0.05$). On the 8th day of the experiment, the SNR values in the cisplatin-only group were significantly decreased at all frequencies compared to baseline ($p < 0.01$). In addition, they were lower than those in the other groups at all frequencies ($p < 0.017$ for 2 kHz, 3 kHz and 4 kHz, $p < 0.001$ for 6 kHz and 8 kHz).

In the 2 ASX+cisplatin groups, there was no significant difference in SNR values on the 8th day of the experiment compared to baseline ($p > 0.05$). The ASX-only group also showed no significant difference in terms of hearing ($p > 0.05$).

Biochemical analysis results

The TAS, TOS and OSI values are summarized in Table 2. The TAS values in the 25 mg/kg ASX+cisplatin group were higher than those in the cisplatin-only group ($p = 0.036$). The TOS and OSI values in the 75 mg/kg ASX+cisplatin group were significantly lower than those in the cisplatin-only group ($p = 0.026$, $p = 0.01$, respectively).

Histopathological results

The histological morphology and cell structure in the control group was normal (Fig. 1). In the ASX and olive oil group, the histological structure of the cochlear tissue was normal. Astaxanthin and olive oil administration did not induce any pathological changes compared with the morphology and cell structure of the control group (Fig. 2,3).

Samples from the cisplatin-only group exhibited an edematous area, formed due to the loss of bipolar neurons of cochlear ganglion cells. Thickening of the acellular basilar and Reissner's membranes was observed. In the organ of Corti, degeneration of the extensions of the inner and outer hair cells and cell bodies was observed. Moreover, focal denudation of the superficial epithelium with stria edema was detected (Fig. 4).

In the 25 mg/kg ASX+cisplatin group, although the integrity of the organ of Corti had been protected, the extensions of the inner and outer hair cells and cell bodies had degenerated. However, although edema was observed in the stria vascularis area, its intensity was lower than in the cisplatin-only group. Spiral neurons showed a normal ganglion cell structure (Fig. 5).

In the 75 mg/kg ASX+cisplatin group, the general histological structure had a normal appearance. However, although the integrity of the organ of Corti had been protected, degeneration was observed in the extensions

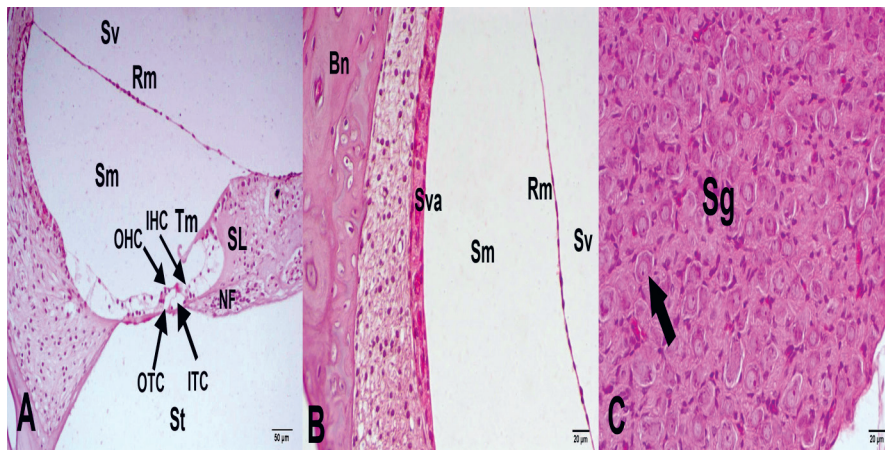

Fig. 1. Image of inner ear structures examined with light microscopy in control group (H&E staining). A. Cochlear structure, $\times 40$ magnification; B. Stria vascularis, $\times 40$ magnification; C. Spiral (cochlear) ganglion, $\times 40$ magnification

Sva – stria vascularis; Rm – Reissner's membrane; Sm – scala media; Sv – scala vestibuli; St – scala tympani; Tm – tectorial membrane; SL – stria limbus; OHC – outer hair cell; IHC – inner hair cell; Sg – spiral (cochlear) ganglion; Bn – bone; arrow – cochlear neurons.



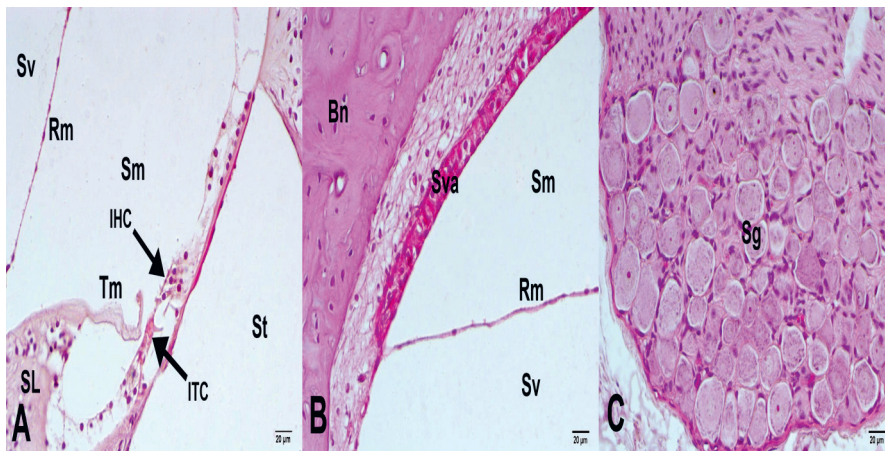

Fig. 2. Image of inner ear structures examined with light microscopy in olive oil group (H&E staining). A. Cochlear structure, $\times 40$ magnification; B. Stria vascularis, $\times 40$ magnification; C. Spiral (cochlear) ganglion, $\times 40$ magnification

Sva – stria vascularis; Rm – Reissner's membrane; Sm – scala media; Sv – scala vestibuli; St – scala tympani; Tm – tectorial membrane; SL – stria limbus; OHC – outer hair cell; IHC – inner hair cell; Sg – spiral (cochlear) ganglion; Bn – bone; arrow – cochlear neurons.

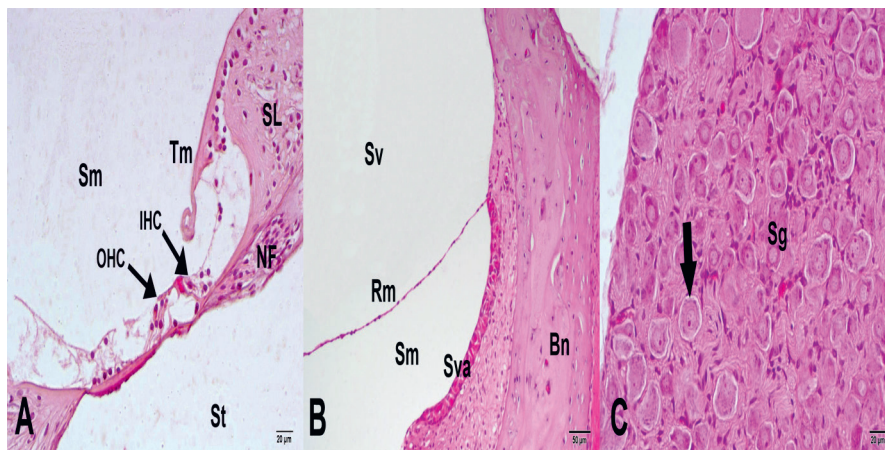

Fig. 3. Image of inner ear structures examined with light microscopy in ASX 75 mg group (H&E staining). A. Cochlear structure, $\times 40$ magnification; B. Stria vascularis, $\times 20$ magnification; C. Spiral (cochlear) ganglion, $\times 40$ magnification

Sva – stria vascularis; Rm – Reissner's membrane; Sm – scala media; Sv – scala vestibuli; St – scala tympani; Tm – tectorial membrane; SL – stria limbus; OHC – outer hair cell; IHC – inner hair cell; Sg – spiral (cochlear) ganglion; Bn – bone; arrow – cochlear neurons.

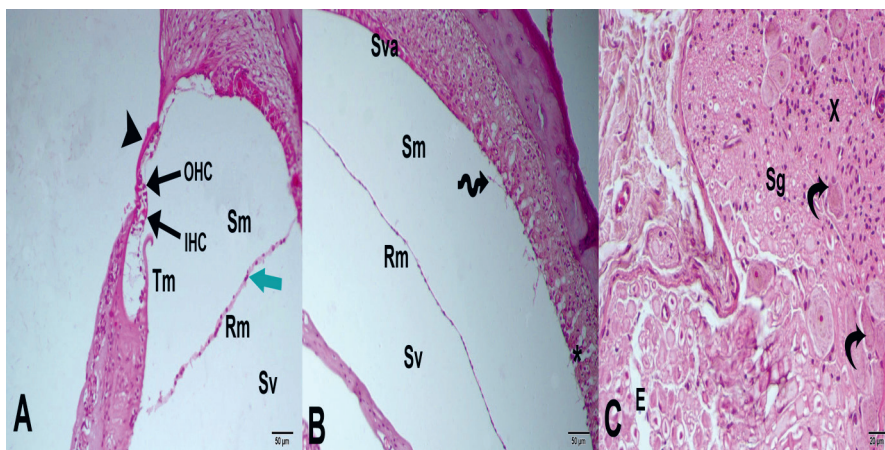

Fig. 4. Image of inner ear structures examined with light microscopy in cisplatin group (H&E staining). A. Cochlear structure; Acicular basilar membrane thickening (arrow head) and Reissner's membrane thickening (green arrow), $\times 20$ magnification; B. Stria vascularis, $\times 20$ magnification; C. Spiral (cochlear) ganglion, $\times 40$ magnification

Sva – stria vascularis; Rm – Reissner's membrane; Sm – scala media; Sv – scala vestibuli; St – scala tympani; Tm – tectorial membrane; SL – stria limbus; OHC – outer hair cell; IHC – inner hair cell; Sg – spiral (cochlear) ganglion; Bn – bone; arrow – cochlear neurons; * stria edema; spiral arrow – focal denudation of superficial epithelium; curved arrow – loss of cochlear bipolar neurons.

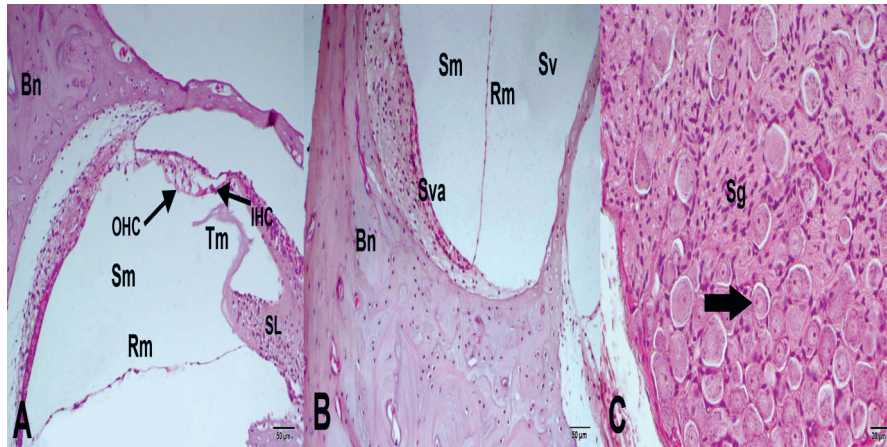

Fig. 5. Image of inner ear structures examined with light microscopy in cisplatin+ASX 25 mg group (H&E staining). A. Cochlear structure, $\times 20$ magnification; B. Stria vascularis, $\times 20$ magnification; C. Spiral (cochlear) ganglion, $\times 40$ magnification

Sva – stria vascularis; Rm – Reissner's membrane; Sm – scala media; Sv – scala vestibuli; St – scala tympani; Tm – tectorial membrane; SL – stria limbus; OHC – outer hair cell; IHC – inner hair cell; Sg – spiral (cochlear) ganglion; Bn – bone; arrow – cochlear neurons.

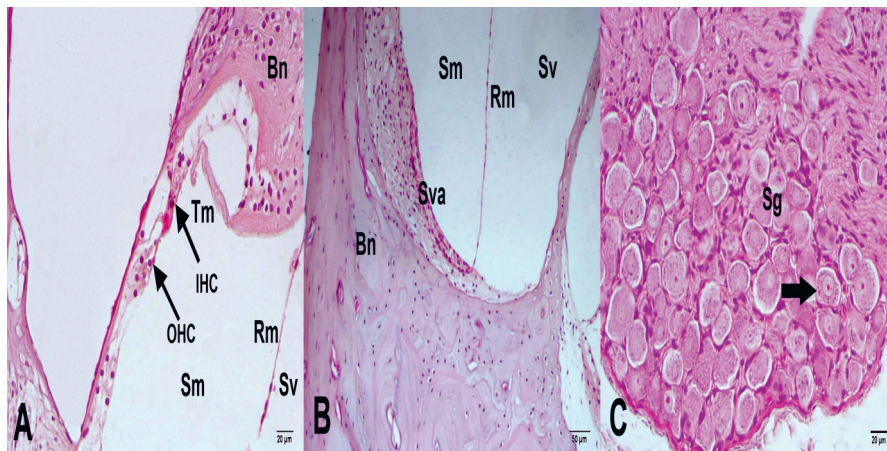

Fig. 6. Image of inner ear structures examined with light microscopy in cisplatin+ASX 75 mg group (H&E staining). A. Cochlear structure, $\times 40$ magnification; B. Stria vascularis, $\times 20$ magnification; C. Spiral (cochlear) ganglion, $\times 40$ magnification

Sva – stria vascularis; Rm – Reissner's membrane; Sm – scala media; Sv – scala vestibuli; St – scala tympani; Tm – tectorial membrane; SL – stria limbus; OHC – outer hair cell; IHC – inner hair cell; Sg – spiral (cochlear) ganglion; Bn – bone; arrow – cochlear neurons.

Table 2. Blood oxidative stress parameters in the groups (mean \pm standard deviation (SD))

Group	TOS ($\mu\text{mol H}_2\text{O}_2$ equivalent/L)	TAS (mmol trolox equivalent/L)	OSI
Control	7.65 \pm 1.22	1.28 \pm 0.11	5.97 \pm 1.42
Olive oil	15.04 \pm 1.10	1.13 \pm 0.11	13.31 \pm 2.88
ASX-only (75 mg/kg)	7.71 \pm 1.82	1.33 \pm 0.21	5.72 \pm 1.16
Cisplatin-only	18.72 \pm 7.35 ^a ($p = 0.005$)	1.07 \pm 0.13 ^a ($p = 0.013$)	17.43 \pm 7.32 ^a ($p = 0.004$)
Cisplatin+ASX 25 mg/kg	15.55 \pm 6.55	1.44 \pm 0.35 ^b ($p = 0.036$)	10.75 \pm 5.70
Cisplatin+ASX 75 mg/kg	10.18 \pm 3.19 ^b ($p = 0.026$)	1.31 \pm 0.12 ^b ($p = 0.008$)	7.74 \pm 0.8 ^b ($p = 0.01$)

^a $p < 0.05$ compared to control group; ^b $p < 0.05$ compared to cisplatin group; one-way ANOVA/Bonferroni post hoc correction; TOS – total oxidative stress; TAS – total antioxidant capacity; OSI – oxidative stress index; ASX – astaxanthin.

of the inner and outer hair cells and cell bodies, and significant cell spillage was detected. In the organ of Corti, both Reissner's and the tectorial membrane exhibited normal morphology. The stria vascularis and spiral ligament-forming cells were normal in terms of arrangement and nucleus appearance. Spiral ganglion connective tissue cells and pseudounipolar neurons presented a normal ganglion cell structure (Fig. 6).

The median values of the histopathological blind grading of stria edema, inner and outer cell degeneration in the organ of Corti, and degenerative bipolar neuron

density in the groups are summarized in Table 3. No significant difference was observed between the control, olive oil and ASX-only groups in terms of degeneration findings ($p > 0.05$). The ASX 25 mg/kg+cisplatin group ($p = 0.000$, $p = 0.000$, $p = 0.000$, for stria edema, inner and outer cell degeneration in the organ of Corti, and degenerative bipolar neuron, respectively) and ASX 75 mg/kg+cisplatin group ($p = 0.000$, $p = 0.001$, $p = 0.000$, for stria edema, inner and outer cell degeneration in the organ of Corti, and degenerative bipolar neuron, respectively) had significantly lower stria edema, inner and outer cell degeneration

Table 3. Histopathological grading of all groups (median (interquartile range))

Group	Strial edema	Corti degeneration	Bipolar neuron degeneration
Control	0.5 (0–1)	0.5 (0–1)	0 (0–0.5)
Olive oil	0.5 (0–1)	0 (0–0.5)	0 (0–1)
ASX-only (75 mg/kg)	0 (0–0.5)	0 (0–0.5)	0.5 (0–1)
Cisplatin-only	3 (2.5–3) ^a (p = 0.000)	3 (2–3) ^a (p = 0.000)	3 (2.5–3) ^a (p = 0.000)
Cisplatin+ASX 25 mg/kg	1 (1–1.5) ^b (p = 0.000)	1 (1–1) ^b (p = 0.000)	1 (0.5–1) ^b (p = 0.000)
Cisplatin+ASX 75 mg/kg	1 (1–1) ^b (p = 0.000)	1 (1–1) ^b (p = 0.001)	1 (0–1) ^b (p = 0.000)

^ap < 0.05 compared to control group; ^bp < 0.05 compared to cisplatin group; Kruskal–Wallis/Tamhane T2 test; SD – standard deviation; ASX – astaxanthin.

in the organ of Corti, and degenerative bipolar neuron density values than the cisplatin-only group. Moreover, there was no significant difference between the 2 ASX+cisplatin groups in terms of strial edema, degeneration in the organ of Corti and degenerative bipolar neuron density.

Discussion

The prevention of side effects caused by cisplatin is very important for its safe use as an antineoplastic. Although many substances have been trialed to that end, none have been routinely applied in clinical practice.^{1–4} This study evaluated the potential protective effect of ASX on cisplatin-induced ototoxicity. The histopathological findings and hearing test results show that ASX reduces cochlear damage caused by cisplatin. Moreover, the biochemical data show that ASX has antioxidant effects against oxidative stress in the blood, indirectly mitigating cisplatin-induced damages.

In cisplatin-induced ototoxicity, hearing loss is generally reported 3 days after the first cisplatin dose and is usually bilateral. Various cisplatin doses and routes of administration to produce ototoxicity have been examined in previous studies.^{3,4,6} A single dose of 16 mg/kg is generally preferred. Accordingly, we administered cisplatin in a single dose of 16 mg/kg intraperitoneally on the 5th day of the experiment, which induced bilateral ototoxicity on the 8th day. This practice did not cause any deaths.

Several pharmacological agents, such as thymoquinone, curcumin, α -tocopherol, lycopene, α -lipoic acid, and erdosteine, have been used to prevent ototoxic effects of cisplatin.^{1–4} Unfortunately, no agent has been widely accepted for use in clinical practice to date. Therefore, the search for an alternative effective protective treatment continues. Astaxanthin is a carotenoid pigment obtained from the microalga *Hematococcus pluvialis* and other biological sources.⁹ As several studies have demonstrated its strong antioxidant, anti-inflammatory, anticancer, and anti-apoptotic activities,^{10–16} we decided to investigate its potential protective effect on cisplatin-induced ototoxicity. Its safety and tolerability, even at high doses, have been

well established in both animal and clinical studies.^{9–17} In our study, we observed no side effects of ASX in doses of 25 mg/kg and 75 mg/kg.

The mechanism of cisplatin-induced cochlear damage is thought to result from increased amounts of toxic free radicals or cell membrane changes, which cause a decrease in intracellular calcium content.^{5,6} Cisplatin ototoxicity is also believed to be related to a malfunction of the antioxidant system. Impaired antioxidant enzyme activity in the cochlea may result in an increase in reactive oxygen species (ROS), which induce lipid peroxidation, leading to apoptosis of hair cells, support cells, auditory nerves, and the stria vascularis.^{21,22} The antioxidant activity of ASX is known to be 10 times more potent than that of zeaxanthin, lutein and other carotenoids, and 100 times more potent than that of α -tocopherol.²³

Yeh et al.¹⁴ reported that ASX reduced retinal oxidative stress in streptozocin-induced diabetic rats. Mosaad et al.¹⁵ found that ASX protects the kidneys from gentamicin-induced nephrotoxicity. Mizuta et al.¹⁶ demonstrated that it is a potent therapeutic agent for vocal cord scarring through oxidative stress regulation. Wolf et al.¹³ showed that it reduces the production of reactive oxygen radicals by mitochondria and mitigates the loss of mitochondrial function under oxidative stress, concluding that it is a potential therapeutic agent for various diseases involving oxidative stress. We evaluated the antioxidant effect of ASX with TAS, TOS and OSI measurements. Our results show that a high dose of ASX is more effective in reducing oxidative stress caused by cisplatin, but even a lower dose is sufficient to reduce oxidative stress by increasing tissue antioxidant capacity.

The DPOAE tests are an objective and highly selective tool for evaluation of cochlea function. Authors of many studies on cisplatin-induced ototoxicity have used them to evaluate hearing.^{1–4} Similarly, we used DPOAE to assess hearing in rats. In the cisplatin-only group, the DPOAE values at all frequencies were significantly decreased on the 8th day of the experiment compared to baseline, while they were preserved in both ASX+cisplatin groups. Astaxanthin significantly mitigated cisplatin-induced hearing damage, while it had no effect in the control group.

Our histopathological data show that stria edema, inner and outer cell degeneration in the organ of Corti, and degenerative bipolar neuron density in both ASX+cisplatin groups were significantly lower than in the cisplatin-only group. The ASX dose of 75 mg/kg did not cause any pathological changes in tissue morphology and cell structure compared with the control group. These results show that ASX has protective effects against cisplatin-induced ototoxicity and has no ototoxic effects itself. We believe that its protective role is due not only to its antioxidant activity, but also to its anti-inflammatory effect on cisplatin-induced ototoxicity.






Limitations

Certain limitations of this study should be mentioned. Firstly, we could not perform DPOAE measurements at frequencies higher than 8 kHz. Another important limitation is that we only applied H&E staining to the cochlea sections. We did not perform immunohistochemistry staining to demonstrate apoptosis in the cochleae. Finally, the small size of our animal sample constitutes another limitation.

Conclusions

Astaxanthin has protective biochemical, audiological and histopathological effects against cisplatin-induced ototoxicity in both low and high doses. We believe that it may reduce drug side effects in patients undergoing chemotherapy, especially those receiving cisplatin. However, further studies are needed to investigate the effects of ASX on different species, in different doses, and with different routes of administration and treatment durations.

ORCID iDs

Suat Terzi  <https://orcid.org/0000-0002-1131-3649>
 Abdulkadir Özgür  <https://orcid.org/0000-0002-6155-5988>
 Metin Çeliker  <https://orcid.org/0000-0002-9833-402X>
 Tolga Mercantepe  <https://orcid.org/0000-0002-8506-1755>
 Adnan Yilmaz  <https://orcid.org/0000-0003-4842-1173>
 Levent Tümkaya  <https://orcid.org/0000-0002-2814-5194>
 Şeyma Kaya  <https://orcid.org/0000-0002-1150-6467>
 Emine Demir  <https://orcid.org/0000-0003-4087-432X>
 Engin Dursun  <https://orcid.org/0000-0002-2070-8677>

References

1. Yazici ZM, Meric A, Midi A, Arinc YV, Kahya V, Hafiz G. Reduction of cisplatin ototoxicity in rats by oral administration of pomegranate extract. *Eur Arch Otorhinolaryngol.* 2012;269(1):45–52. doi:10.1007/s00405-011-1582-2
2. Kalcioğlu MT, Kizilay A, Gulec M, et al. The protective effect of erdosteine against ototoxicity induced by cisplatin in rats. *Eur Arch Otorhinolaryngol.* 2005;262(10):856–863. doi:10.1007/s00405-004-0909-7
3. Ozkırış M, Kapusuz Z, Karaçavuş S, Saydam L. The effects of lycopene on cisplatin-induced ototoxicity. *Eur Arch Otorhinolaryngol.* 2013;270(12):3027–3033. doi:10.1007/s00405-013-2352-0
4. Özdemir D, Özgür A, Kalkan Y, et al. The protective effects of whortleberry extract against cisplatin-induced ototoxicity in rats. *Braz J Otorhinolaryngol.* 2019;85(1):55–62. doi:10.1016/j.bjorl.2017.10.009
5. Rabik CA, Dolan ME. Molecular mechanisms of resistance and toxicity associated with platinating agents. *Cancer Treat Rev.* 2007;33(1):9–23. doi:10.1016/j.ctrv.2006.09.006
6. Laurell G, Bagger-Sjöbäck D. Dose-dependent inner ear changes after i.v. administration of cisplatin. *J Otolaryngol.* 199;20(3):158–167. PMID:1870163
7. Sluyter S, Klis SF, de Groot JC, Smoorenburg GF. Alterations in the stria vascularis in relation to cisplatin ototoxicity and recovery. *Hear Res.* 2003;185(1–2):49–56. doi:10.1016/s0378-5955(03)00260-0
8. Giordano P, Lorito G, Ciorba A, Martini A, Hatzopoulos S. Protection against cisplatin ototoxicity in a Sprague-Dawley rat animal model. *Acta Otorhinolaryngol Ital.* 2006;26(4):198–207. PMID:18236636
9. Wu H, Niu H, Shao A, et al. Astaxanthin as a potential neuroprotective agent for neurological diseases. *Mar Drugs.* 2015;13(9):5750–5766. doi:10.3390/md13095750
10. Naguib YM. Antioxidant activities of astaxanthin and related carotenoids. *J Agric Food Chem.* 2000;48(4):1150–1154. doi:10.1021/jf991106k
11. Zheng D, Li Y, He L, et al. The protective effect of astaxanthin on fetal alcohol spectrum disorder in mice. *Neuropharmacology.* 2014;84:13–18. doi:10.1016/j.neuropharm.2014.04.013
12. Turkez H, Geyikoglu F, Yousef MI. Beneficial effect of astaxanthin on 2,3,7,8-tetrachlorodibenzo-p-dioxin-induced liver injury in rats. *Toxicol Ind Health.* 2013;29(7):591–599. doi:10.1177/0748233711434959
13. Wolf AM, Asoh S, Hiranuma H, et al. Astaxanthin protects mitochondrial redox state and functional integrity against oxidative stress. *J Nutr Biochem.* 2010;21(5):381–389. doi:10.1016/j.jnutbio.2009.01.011
14. Yeh PT, Huang HW, Yang CM, Yang WS, Yang CH. Astaxanthin inhibits expression of retinal oxidative stress and inflammatory mediators in streptozotocin-induced diabetic rats. *PLoS One.* 2016;11(1):e0146438. doi:10.1371/journal.pone.0146438
15. Mosaad YO, Gobba NA, Hussein MA. Astaxanthin: A promising protector against gentamicin-induced nephrotoxicity in rats. *Curr Pharm Biotechnol.* 2016;17(13):1189–1197. doi:10.2174/1389201017666160922110740
16. Mizuta M, Hirano S, Hiwatashi N, et al. Effect of astaxanthin on vocal fold wound healing. *Laryngoscope.* 2014;124(1):E1–E7. doi:10.1002/lary.24197
17. Chew BP, Park JS, Wong MW, Wong TS. A comparison of the anticancer activities of dietary beta-carotene, canthaxanthin and astaxanthin in mice in vivo. *Anticancer Res.* 1999;19(3A):1849–1853. PMID:10470126
18. Spiller GA, Dewell A. Safety of an astaxanthin-rich *Haematococcus pluvialis* algal extract: A randomized clinical trial. *J Med Food.* 2003;6(1):51–56. doi:10.1089/109662003765184741
19. Erel O. A novel automated method to measure total antioxidant response against potent free radical reactions. *Clin Biochem.* 2004;37(2):112–119. doi:10.1016/j.clinbiochem.2003.10.014
20. Erel O. A new automated colorimetric method for measuring total oxidant status. *Clin Biochem.* 2005;38(12):1103–1111. doi:10.1016/j.clinbiochem.2005.08.008
21. Rybak LP. Mechanisms of cisplatin ototoxicity and progress in ototoxicity protection. *Curr Opin Otolaryngol Head Neck Surg.* 2007;15(5):364–369. doi:10.1097/MOO.0b013e3282ee452
22. Clerici WJ, DiMartino DL, Prasad MR. Direct effects of reactive oxygen species on cochlear outer hair cell shape in vitro. *Hear Res.* 1995;84(1–2):30–40. doi:10.1016/0378-5955(95)00010-2
23. Kim JH, Kim YS, Song GG, Park JJ, Chang HI. Protective effect of astaxanthin on naproxen-induced gastric antral ulceration in rats. *Eur J Pharmacol.* 2005;514(1):53–59. doi:10.1016/j.ejphar.2005.03.034